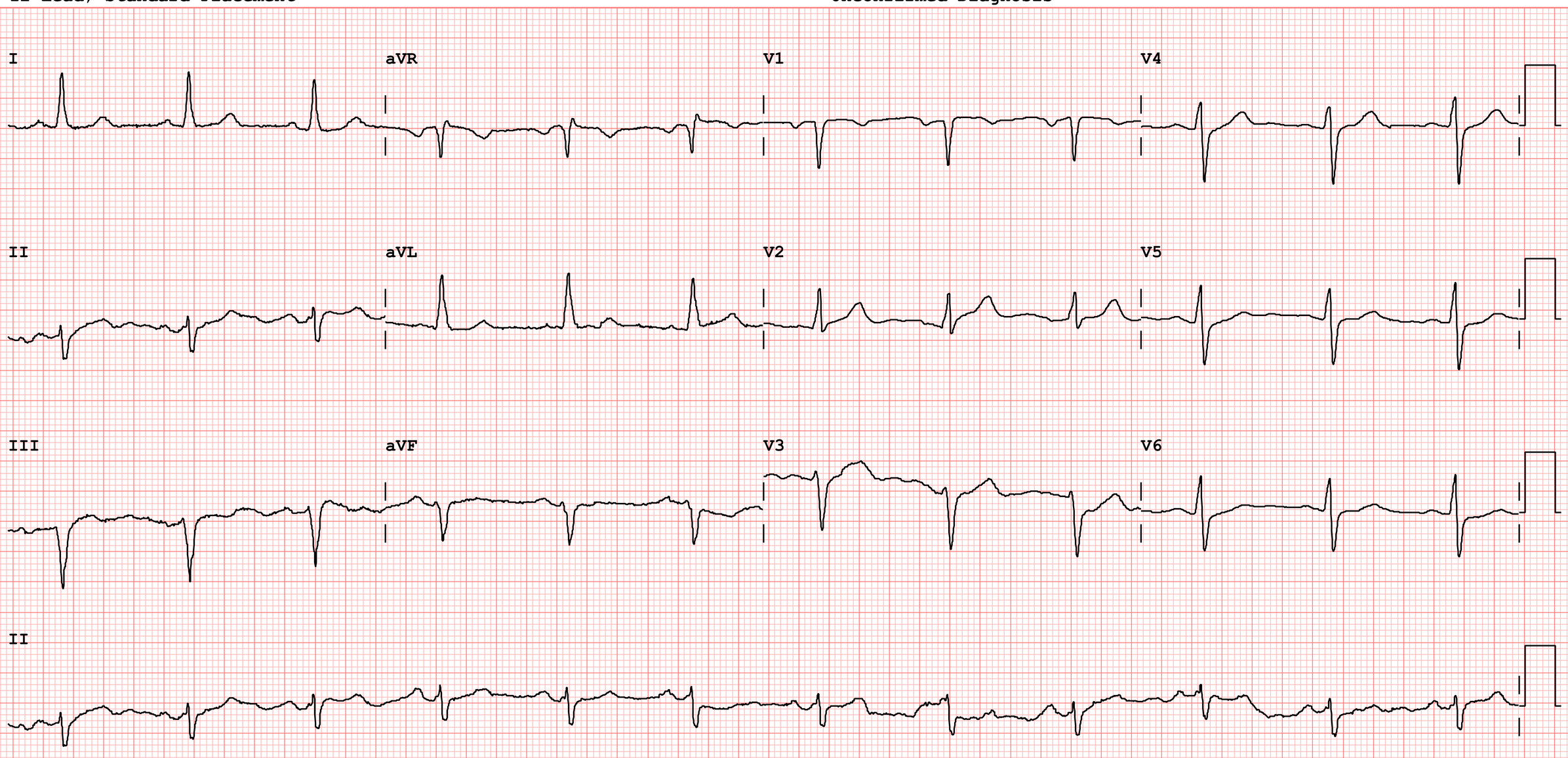
SINGIREDDY VENKATREDDY 22/04/2022 17:50:49

73 Years Male SRINIVASA HEART CENTRE,HNK,WGL.

Rate	71	. SINUS RHYTHM	normal P axis, V-rate 50- 99
RR	845	. PROBABLE LEFT ATRIAL ENLARGEMENT	P >50mS, <-0.10mV V1
PR	169	. LEFT AXIS DEVIATION	QRS axis (-30,-90)
QRSD	111	. ABNORMAL R-WAVE PROGRESSION, EARLY TRANSITION	QRS area>0 in V2
QT	410	. BASELINE WANDER IN LEAD(S) V3	
QTcB	446		
QTcF	434		
--AXIS--			
P	21		
QRS	-43		
T	22		

- BORDERLINE ECG -

12 Lead; Standard Placement Unconfirmed Diagnosis



Device: Speed: 25 mm/sec Limb: 10 mm/mV Chest: 10.0 mm/mV F 60~ 0.15-150 Hz 100B CL P?